LUMPS, BUMPS, AND OOZE

BY TAMI ARNETT, CPOA, ABOC - TAMITEACHESEYES@GMAIL.COM

Test what you already know—use your internet browser Pollev.com/tamia307

DIRECTIONAL TERMS



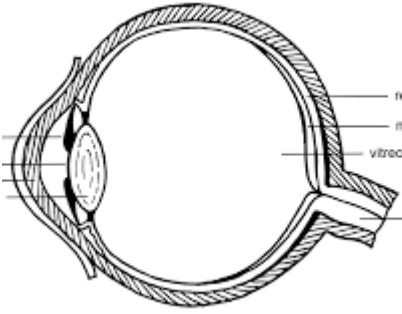

ANTERIOR: _____

POSTERIOR: _____

SUPERIOR: _____

INFERIOR: _____



MEDIAL: _____ LATERAL: _____

OD: _____ OS: _____ OU: _____

PREFIXES

A-, AN-: _____
ANISO-: _____
ANTI-: _____
BI/DI-: _____
EX-: _____
HETERO: _____
HYPER-: _____
HYPO-: _____
INTRA-: _____
PARA/PERI-: _____
PHOTO-: _____
PSEUDO--: _____
SUB-: _____
TON: _____

ROOT WORDS

BLEPH: _____
CHROM: _____
COR, CORE: _____
DIPL: _____
IRID, IRI: _____
KERAT: _____
OCUL, OPHTHALM: _____
PAPILL: _____
PATH: _____
PHAKIC: _____
PHOT: _____

SUFFIXES

-ECTOMY: _____
-IA: _____
-ITIS: _____
-METER: _____
-OCULAR: _____
-OLOGIST: _____
-OLOGY: _____
-OMA: _____
-OPIA: _____
-OSIS: _____
-PATHY: _____
-PLASTY: _____
PHOBIA: _____
-SCOPE: _____
-TOTOMY: _____

EYELIDS

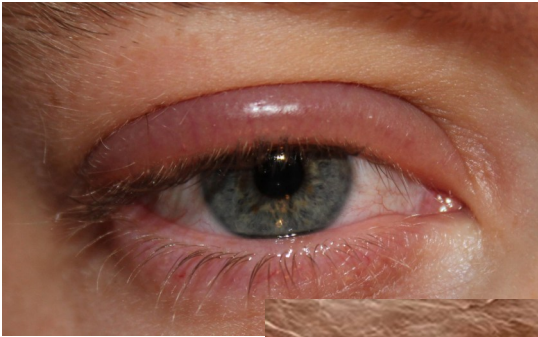

BLEPHARITIS: _____



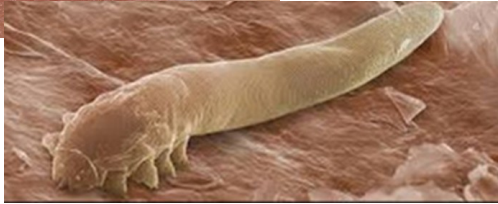

DEMODEX: _____

GLANDS/DUCTS



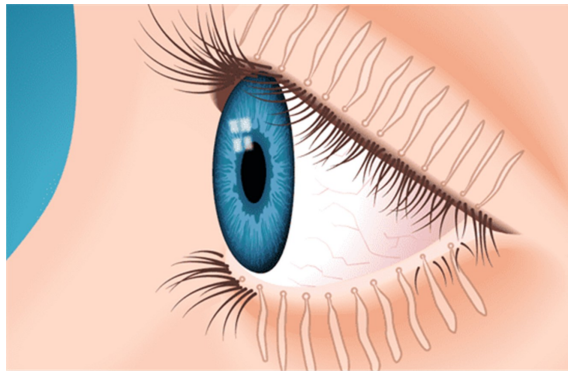

MEIBOMIAN GLAND DYSFUNCTION (MGD): _____

HORDEOLUM: _____

CHALAZION: _____



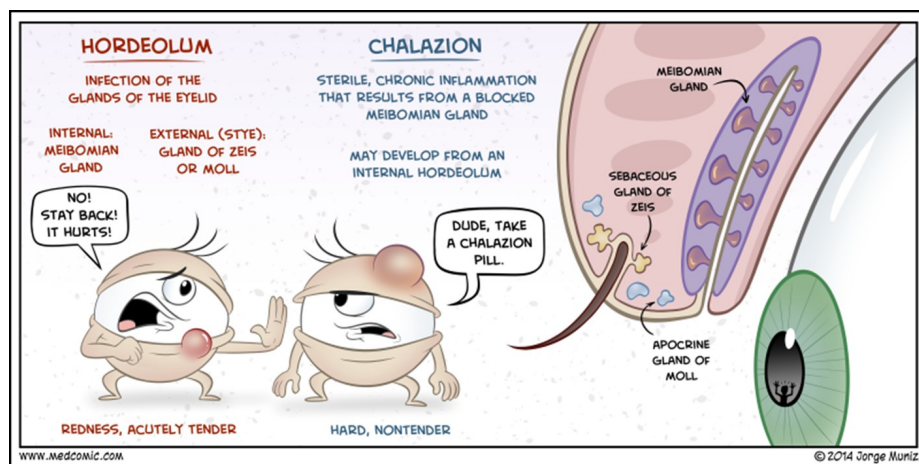

EXTRAOCULAR MUSCLES (EOM)



EXO-: _____

ESO-: _____

-TROPIA: _____

-PHORIA: _____

STRABISMUS: _____

AMBLYOPIA: _____

CORNEA (KERAT)

KERATOCONUS: _____

SUPERIOR PUNCTATE KERATITIS (SPK): _____



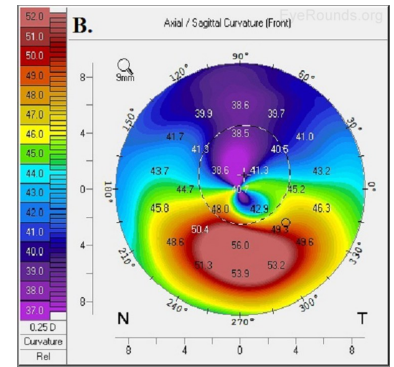

PTERYGIUM: _____



CONJUNCTIVA

PINGUECULA: _____



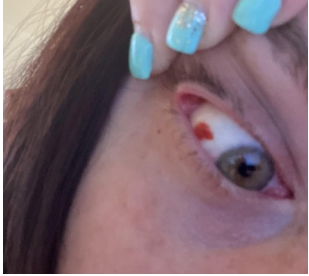

CONJUNCTIVITIS: _____

GIANT PAPILLARY CONJUNCTIVITIS (GPC): _____

SUB CONJUNCTIVAL HEMORRHAGE: _____

CRYSTALLINE LENS (PHAKIC)

CATARACTS: _____

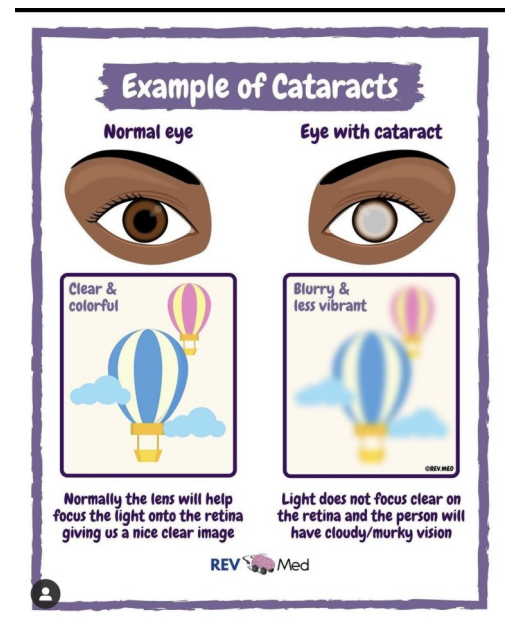

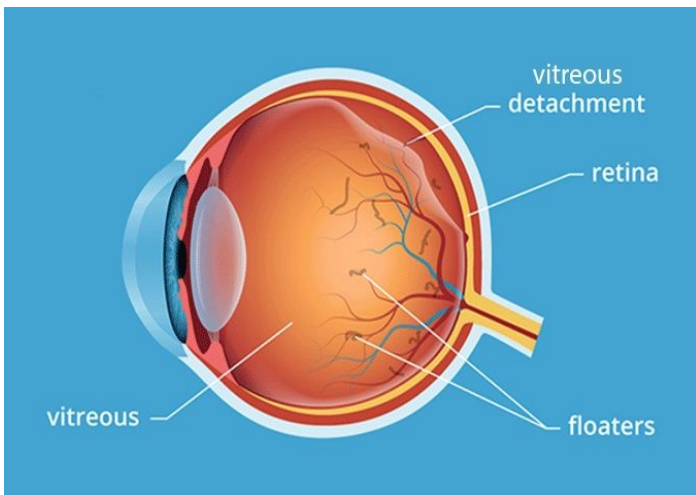

VITREOUS HUMOR

POSTERIOR VITREOUS DETACHMENT (PVD): _____

FLOATERS: _____

RETINA



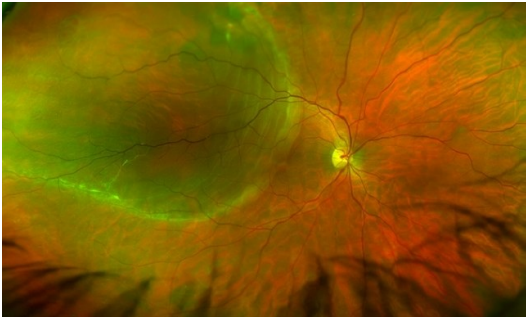

DETACHED RETINA: _____

DIABETIC RETINOPATHY: _____

MACULA

AGE RELATED MACULAR DEGENERATION (ARMD):

DRUSEN: _____



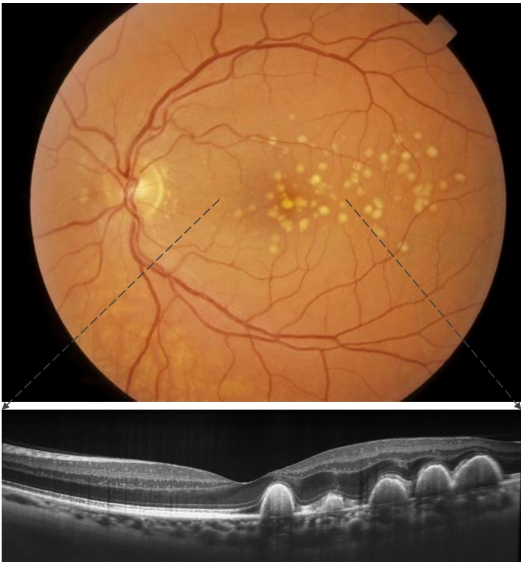

OPTIC NERVE



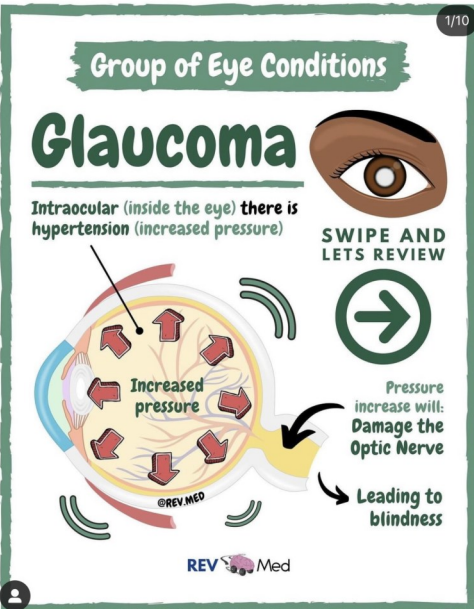

CUP –TO-DISC RATIO: _____

GLAUCOMA: _____
